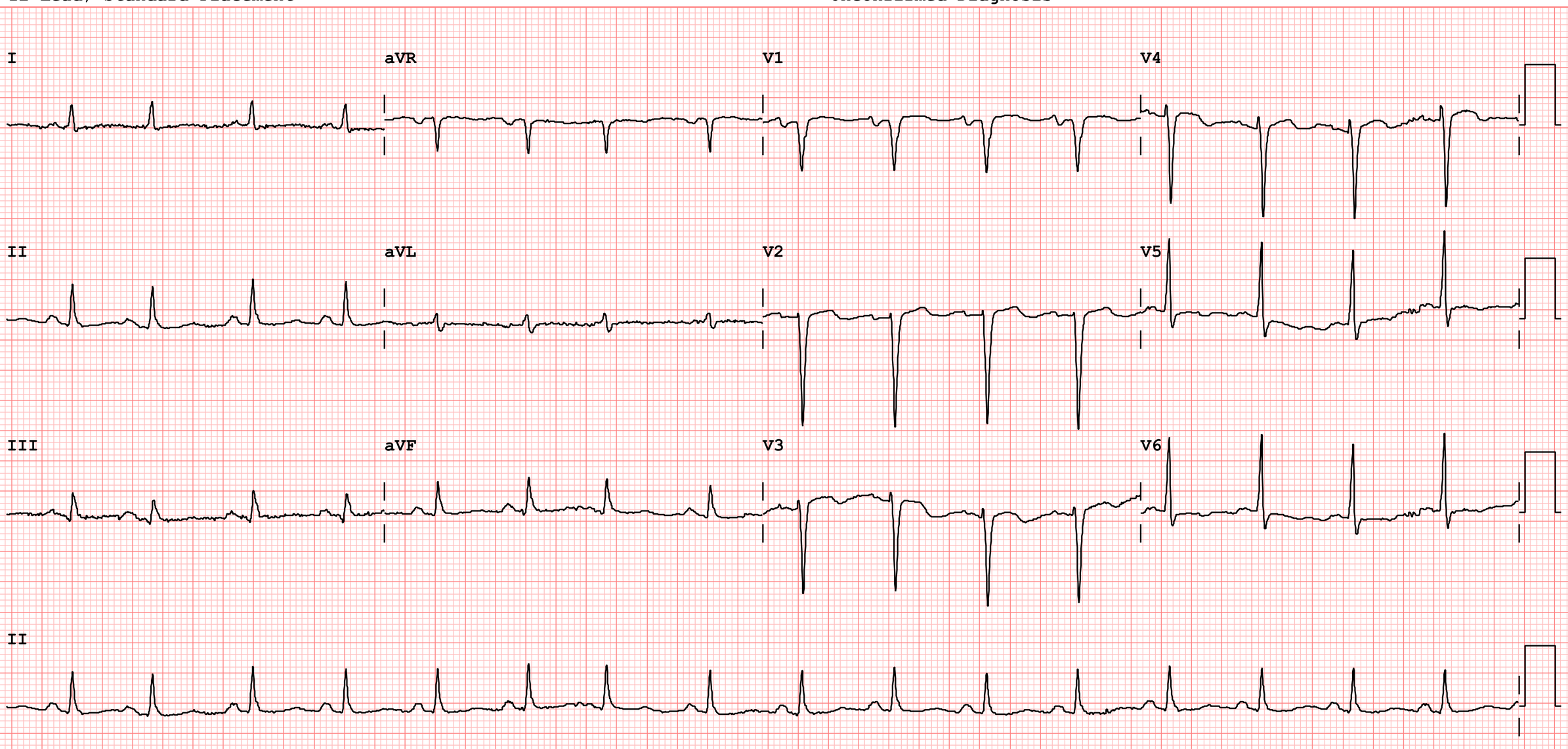
RAVURI SATHYANARAYANA 02/08/2021 14:03:30

70 Years Male SRINIVASA HEART CENTRE,HNK,WGL.

Rate	99	. SINUS RHYTHM	normal P axis, V-rate 50- 99
RR	606	. ATRIAL PREMATURE COMPLEXES	SV complexes w/ short R-R intvls
PR	152	. CONSIDER ANTERIOR INFARCT	Q >30mS in V2-V5
QRSD	92	. NONSPECIFIC T ABNORMALITIES, LATERAL LEADS	T <-0.10mV, I aVL V5 V6
QT	415	. PROLONGED QT INTERVAL	QTc >500mS
QTcB	533		
QTcF	490		
--AXIS--			
P	72		
QRS	61		
T	57		

- ABNORMAL ECG -

12 Lead; Standard Placement Unconfirmed Diagnosis



Device: Speed: 25 mm/sec Limb: 10 mm/mV Chest: 10.0 mm/mV F 60~ 0.15-150 Hz 100B CL P?